



10  
Pg

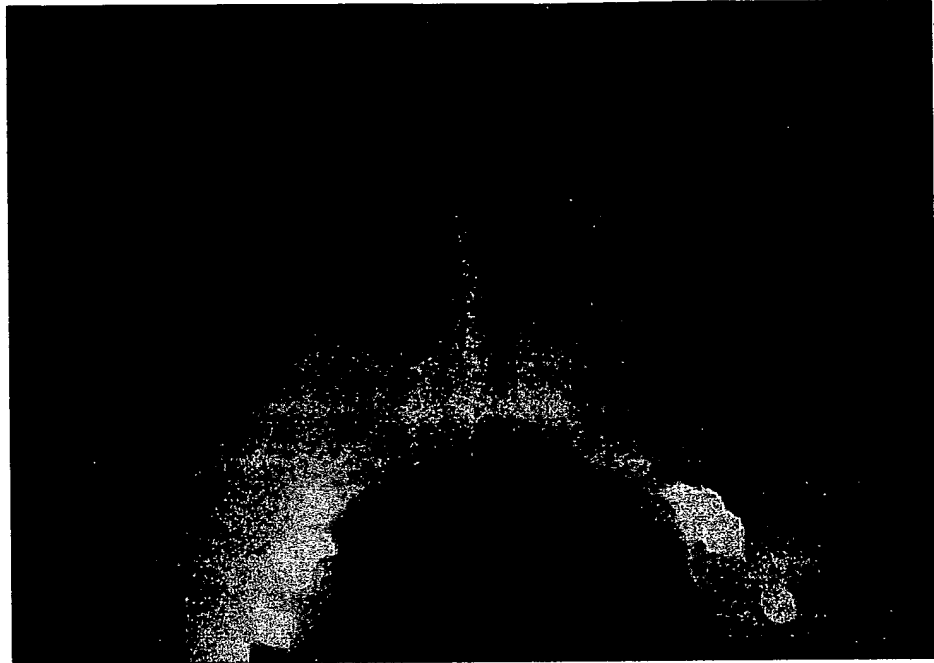

Figure 1: Photographs of X-ray Paranasal sinuses (PNS) of a 42 years old male patient, with a 15 years history of allergic rhino-sinusitis. Figure 1: X-ray PNS shows thickening of the mucosal lining of the right maxillary antrum and bilateral hypertrophy of nasal turbinates, patient treated by conventional therapy.

Figure 2: same patient, 5 months after treatment with 2 courses of immunoferon therapy, showing very good resolution of the mucosal thickening of the right maxillary antrum, better aeration of the nasal cavity and mild-moderate resolution of the turbinate hypertrophy.